

Table of Contents

PLANES 3

SCIENTIFIC ROOTS FOR BODY PLANES 3

PLANES

- PLANES OF HUMAN BODY ARE MAINLY
 - CENTRAL PLANES
 - median or sagittal
 - frontal plane
 - transverse plane or diaphragmatic plane
 - ADJACENT PLANES

LATIN	ENGLISH
Plana frontalia; plana coronalia	Frontal planes; coronal planes
Plana horizontalia	Horizontal planes
Plana sagittalia	Sagittal planes
Planum medianum	Median plane; median sagittal plane
Plana paramediana	Paramedian planes
Plana transversalia	Transverse planes
Planum transpyloricum	Transpyloric plane
Planum subcostale	Subcostal plane
Planum supracristale	Supracristal plane
Planum intertuberculare	Intertubercular plane
Planum interspinale	Interspinous plane

SCIENTIFIC ROOTS FOR BODY PLANES

2D PLANES		
Coronalis	Coronal	

Sagittalis	Sagittal	

Dexter	Right	

Sinister	Left	

2D PLANES		
Anterior	Anterior	 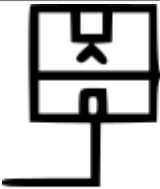 Anterior
Posterior	Posterior	 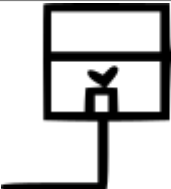 Posterior
Ventralis	Ventral	  Ventral
Dorsalis	Dorsal	  Dorsal
Frontalis	Frontal	  Front
Occipitalis	Occipital	  Behind
Rostralis	Rostral	 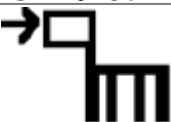 ROSTRAL

2D PLANES		
Medianus	Median	  Centre
Medialis	Medial	 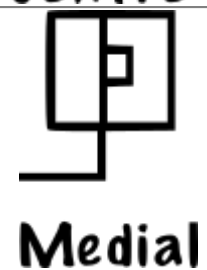 Medial
Lateralis	Lateral	 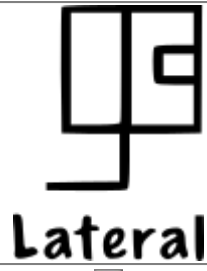 Lateral
Centralis	Central	

Periphericus; peripheralis	Peripheral	  Peripheral
Proximalis	Proximal	  Proximal
Distalis	Distal	  Distal

From:
<https://mail.mantrakshar.co.in/> - Kshtrgyn

Permanent link:
https://mail.mantrakshar.co.in/doku.php/en/human/body_planes?rev=1723394772

Last update: 2024/08/11 16:46



