Table of Contents

JUGULAR FORAMEN 3

JUGULAR FORAMEN

EXPLODED VIEW OF RIGHT JUGULAR FORAMEN



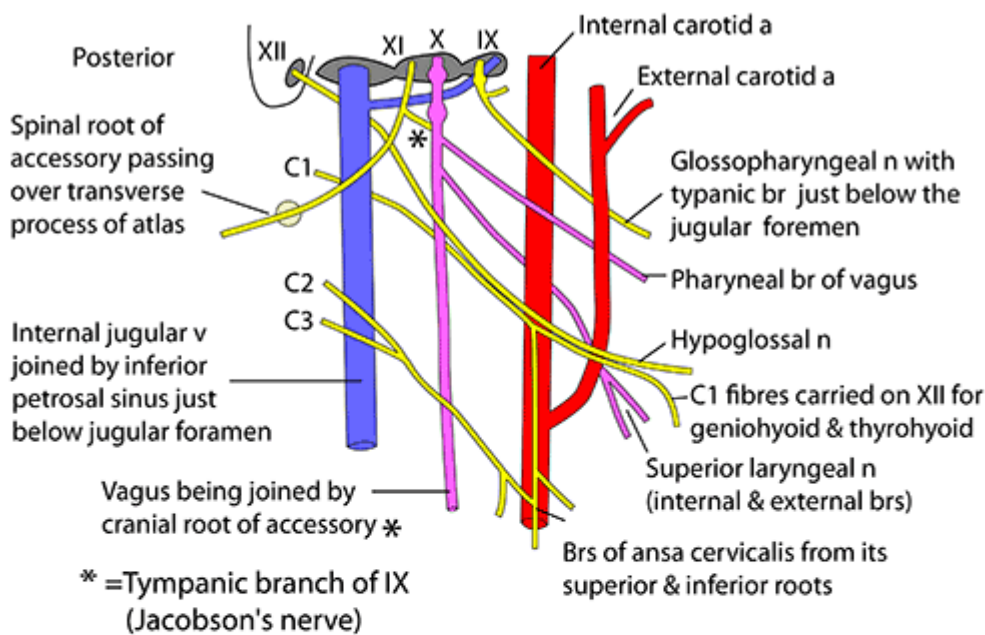

Note:

1. Hypoglossal nerve passes lateral to internal & external carotic arteries
2. Superior laryngeal nerve passes medial to both arteries
3. Glossopharyngeal & pharyngeal branch of vagus pass between them

- The vagus lies most medial in the foramen
- Glossopharyngeal nerve & inferior petrosal sinus exit from the anterior compartment of the foramen
- Vagus & accessory nerves exit from the middle compartment
- The sigmoid sinus exits from the posterior compartment, is soon joined by the inferior petrosal sinus to become the internal jugular vein

From:

<https://mail.mantrakshar.co.in/> - Kshtrgyn

Permanent link:

<https://mail.mantrakshar.co.in/doku.php/en/jugular-foramen?rev=1660561289>

Last update: 2022/08/15 11:01

