

Table of Contents

LIST OF ARTERIES OF HUMAN BODY

Arteries of Head and Neck

Arteries of Upper Extremity

Arteries of Trunk

Arteries of Lower extremity

3

3

3

4

4

LIST OF ARTERIES OF HUMAN BODY

- The aorta
 - The arteries of the head and neck
 - The common carotid artery
 - The external carotid artery
 - The triangles of the neck
 - The internal carotid artery
 - The arteries of the [brain](#)
 - The arteries of the upper extremity
 - The subclavian artery
 - The axilla
 - The axillary artery
 - The brachial artery
 - The radial artery
 - The ulnar artery
 - The arteries of the [trunk](#)
 - The descending aorta
 - The thoracic aorta
 - The [abdominal aorta](#)
 - The common iliac arteries
 - The hypogastric artery
 - The external iliac artery
 - The arteries of the lower extremity
 - The femoral artery
 - The popliteal artery
 - The [anterior tibial artery](#)
 - The arteria dorsalis pedis
 - The posterior tibial artery

Arteries of Head and Neck

Carotid artery	

Circle of willis	
MAXILLARY ARTERY	

meningeal artery	
ophthalmic artery	

Arteries of Upper Extremity

axillary artery	

---------------------------------	---

brachial artery	

subclavian-artery	

Arteries of Trunk

aorta	
superior mesenteric artery	

inferior mesenteric artery	

intercostal artery	
internal thoracic artery	

Arteries of Lower extremity

iliac artery	
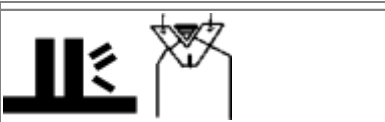

femoral artery	
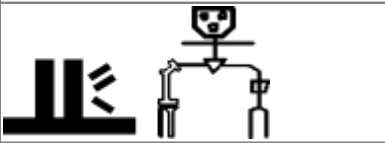

Profunda Femoris Artery	
popliteal artery	
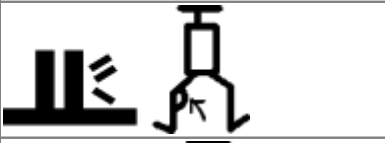

fibular artery	
	
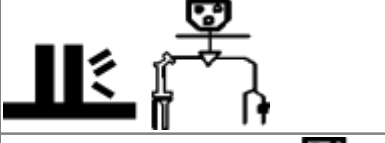

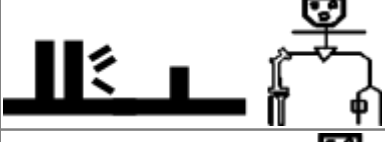

posterior tibial artery	

dorsalis pedis artery	

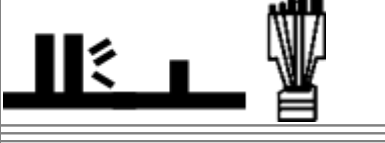

From:

<https://mail.mantrakshar.co.in/> - Kshtrgyn

Permanent link:

https://mail.mantrakshar.co.in/doku.php/en/list_of_arteries?rev=1683638762

Last update: **2023/05/09 13:26**

