

Table of Contents

MAXILLARY ARTERY

3

MAXILLARY ARTERY

MAXILLARY ARTERY

In infratemporal fossa, either within or lateral to the superficial head of lateral pterygoid muscle.

This muscle is shown below



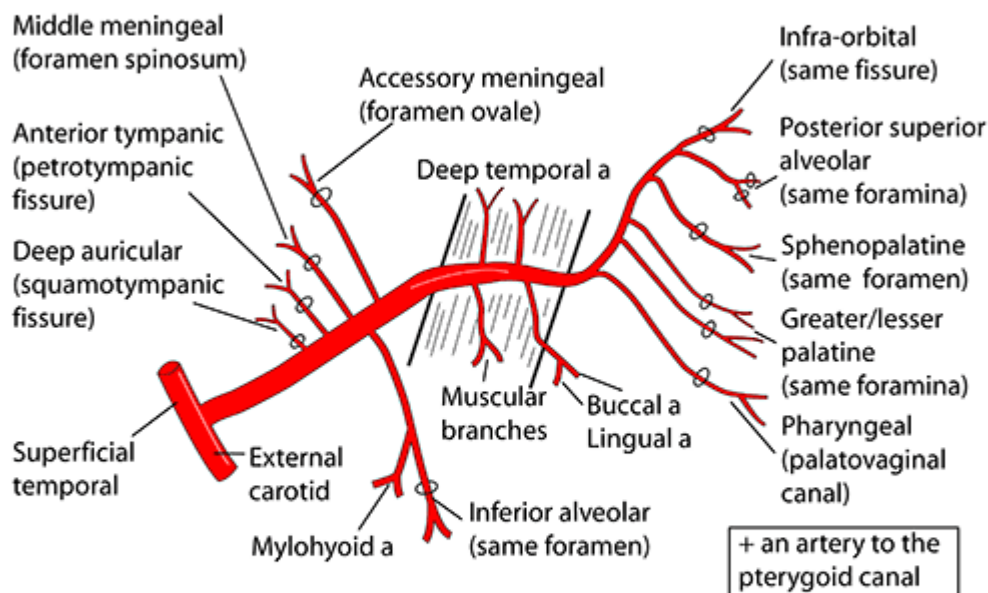

**BEFORE LATERAL
PTERYGOID
5 BRANCHES
INTO BONE**

**LATERAL OR
WITHIN LATERAL
PTERYGOID. 4/5
BRANCHES TO
SOFT TISSUE**

**BEYOND
LATERAL
PTERYGOID
5/6 BRANCHES
WITH NERVES**

From:

<https://mail.mantrakshar.co.in/> - Kshtrgyn

Permanent link:

<https://mail.mantrakshar.co.in/doku.php/en/maxillary-artery?rev=1646900133>

Last update: **2022/03/10 08:15**

