

Table of Contents

NECK 3

TRIANGLES OF NECK 3

ANTERIOR TRIANGLE OF NECK 3

POSTERIOR TRIANGLE OF NECK 3

NECK

- Deep fascia of neck
- Neck flexion
- Neck extension
- Neck rotation



TRIANGLES OF NECK

ANTERIOR TRIANGLE OF NECK

RIGHT ANTERIOR TRIANGLE OF NECK DIAGRAM OF CONTENTS



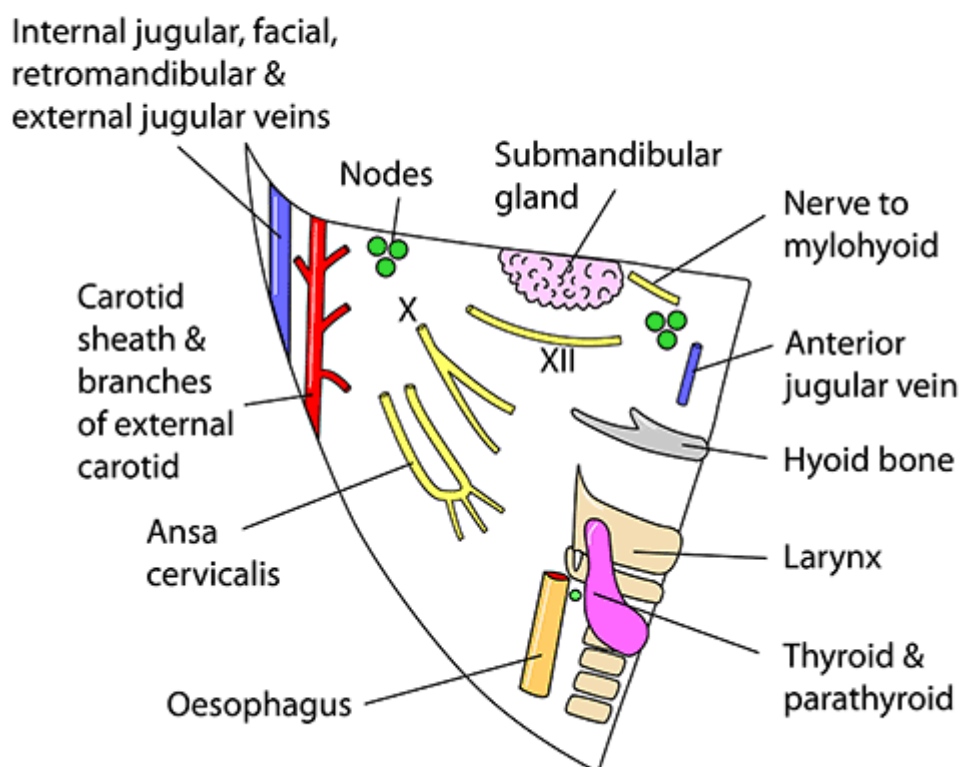

POSTERIOR TRIANGLE OF NECK

POSTERIOR TRIANGLE OF NECK

- **Boundaries:** Posterior border of sternocleidomastoid, anterior border of trapezius, mid 1/3 clavicle
- **Shape:** Spiral
- **Roof:** Investing fascia, platysma, external jugular vein
- **Floor:** Prevertebral fascia covering muscles, subclavian artery, trunks of brachial plexus & cervical plexus
- **Contents:**
 - **Arteries:** Occipital, superficial cervical, suprascapular
 - **Veins:** Transverse cervical, suprascapular, external jugular
 - **Nerves:** Branches of cervical plexus, spinal root of accessory
 - **Muscle:** Omohyoid with its sling
 - **Lymph nodes:** Occipital (rubella/scalp infections)
Supraclavicular (part of the deep chain)



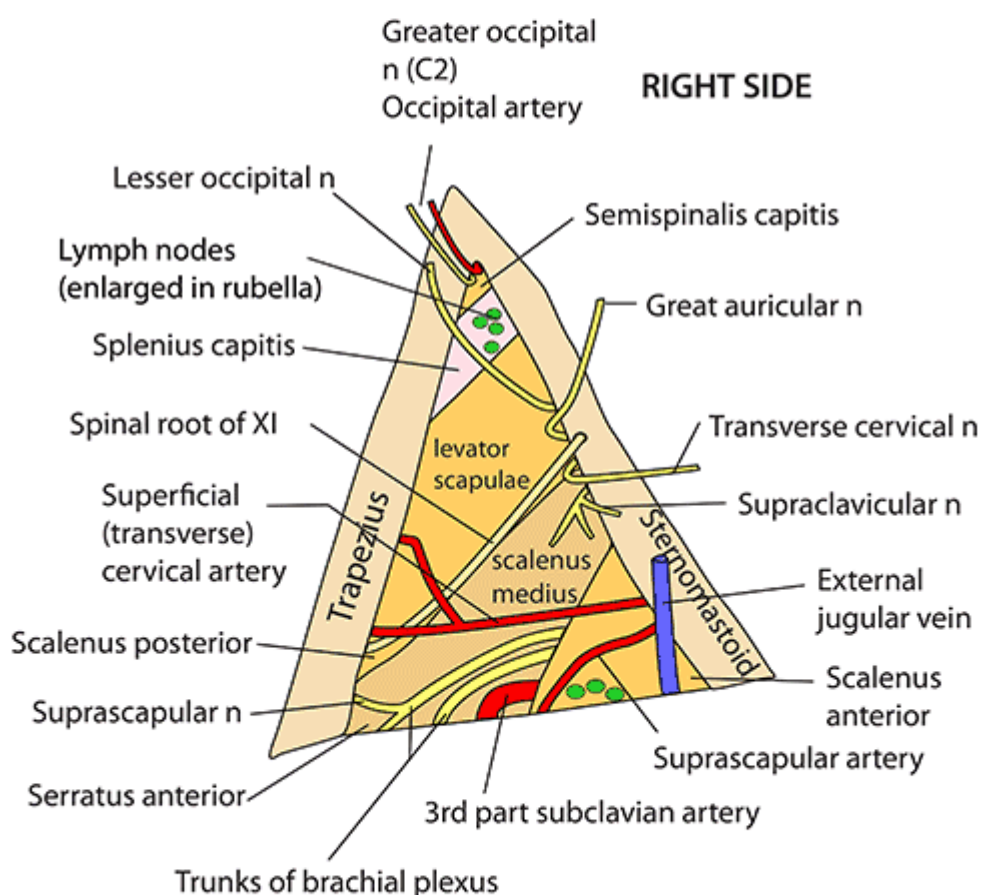

Surface anatomy of spinal root of XI in posterior triangle:

1. Earlobe to 5cm up trapezius. OR 2. 1/3 down posterior border of sternocleidomastoid to 1/3 up anterior border of trapezius

ANTERIOR TRIANGLE OF NECK SUPRAHYOID AND STRAP MUSCLES

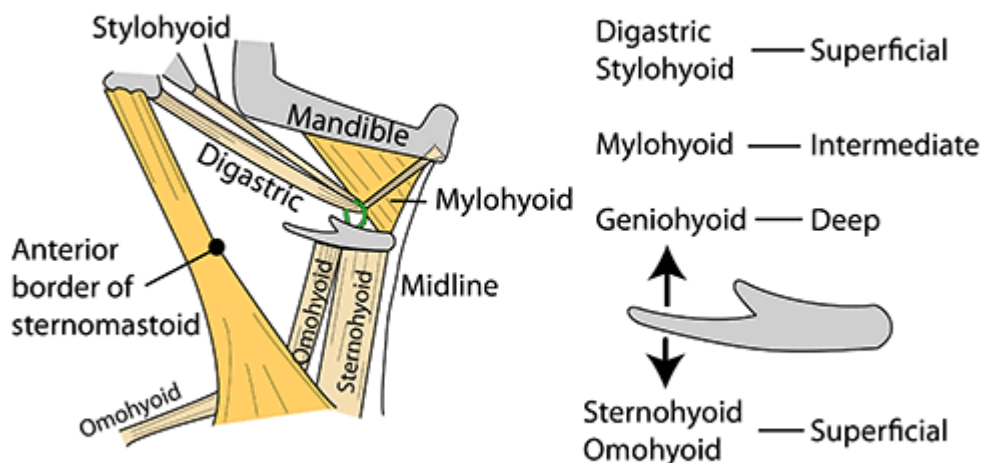

Sternomastoid: Each acting alone gives flexion & lateral rotation but acting together - protrusion of head
 N: Spinal root of accessory (C1-5)

MUSCLES

Lie between pretracheal & investing fasciae. Supplied by anterior rami of C1-3, ansa cervicalis, facial nerve & nerve to mylohyoid (Vc)

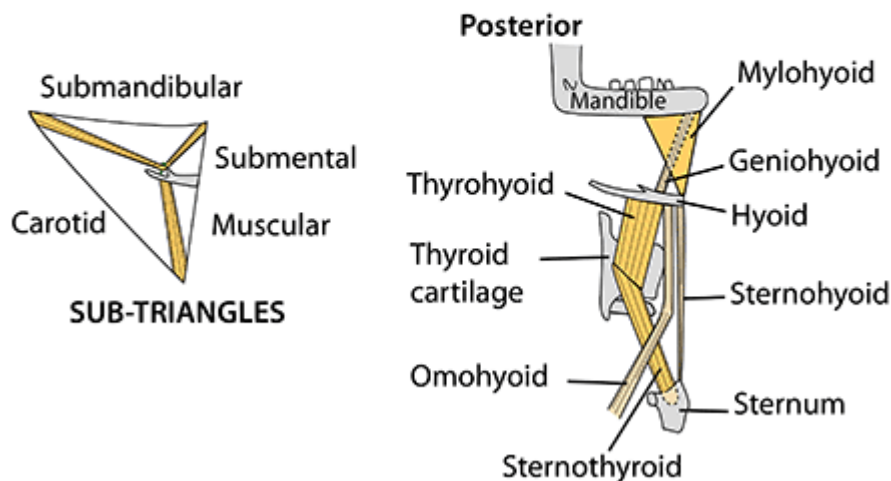

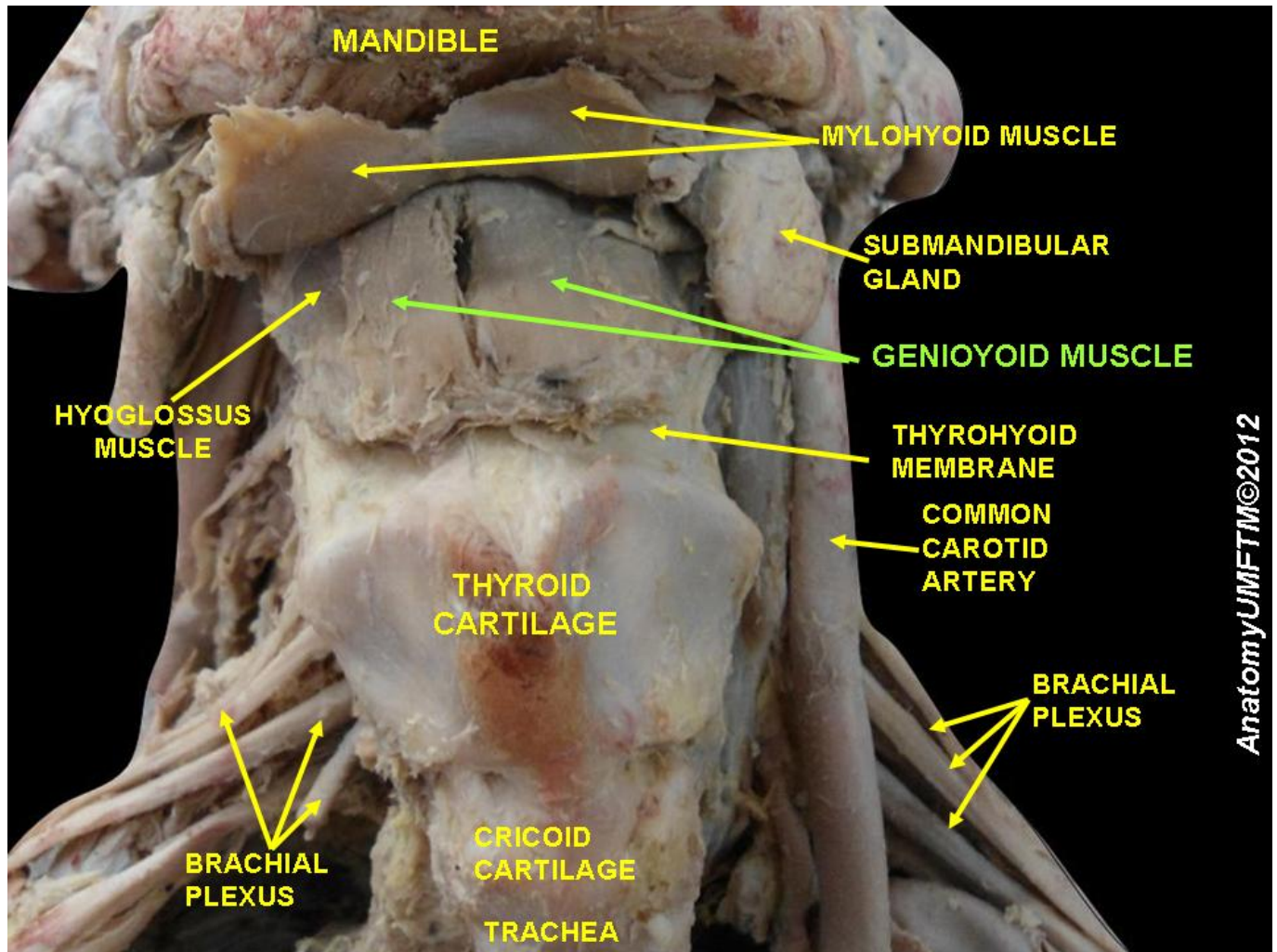

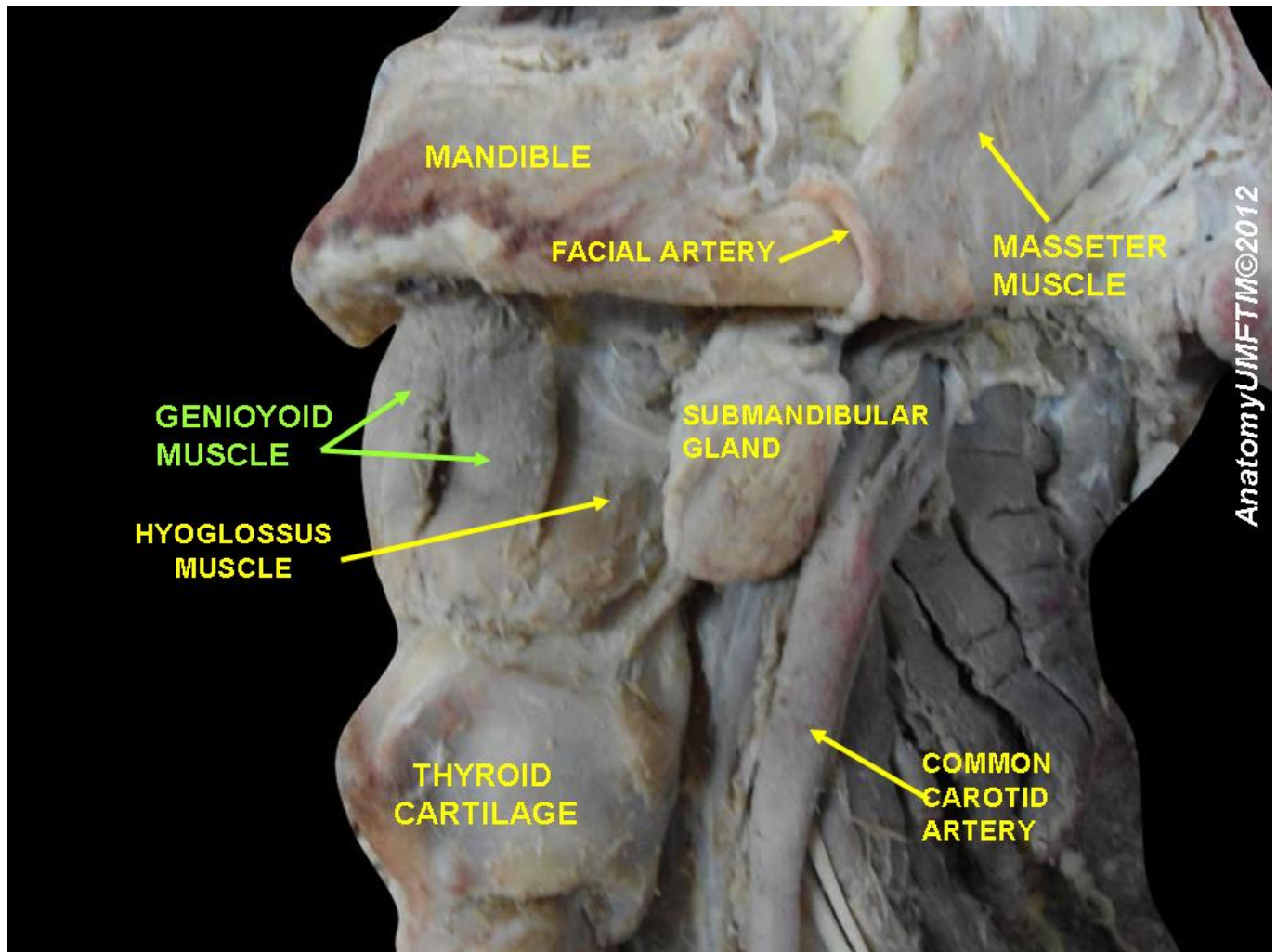

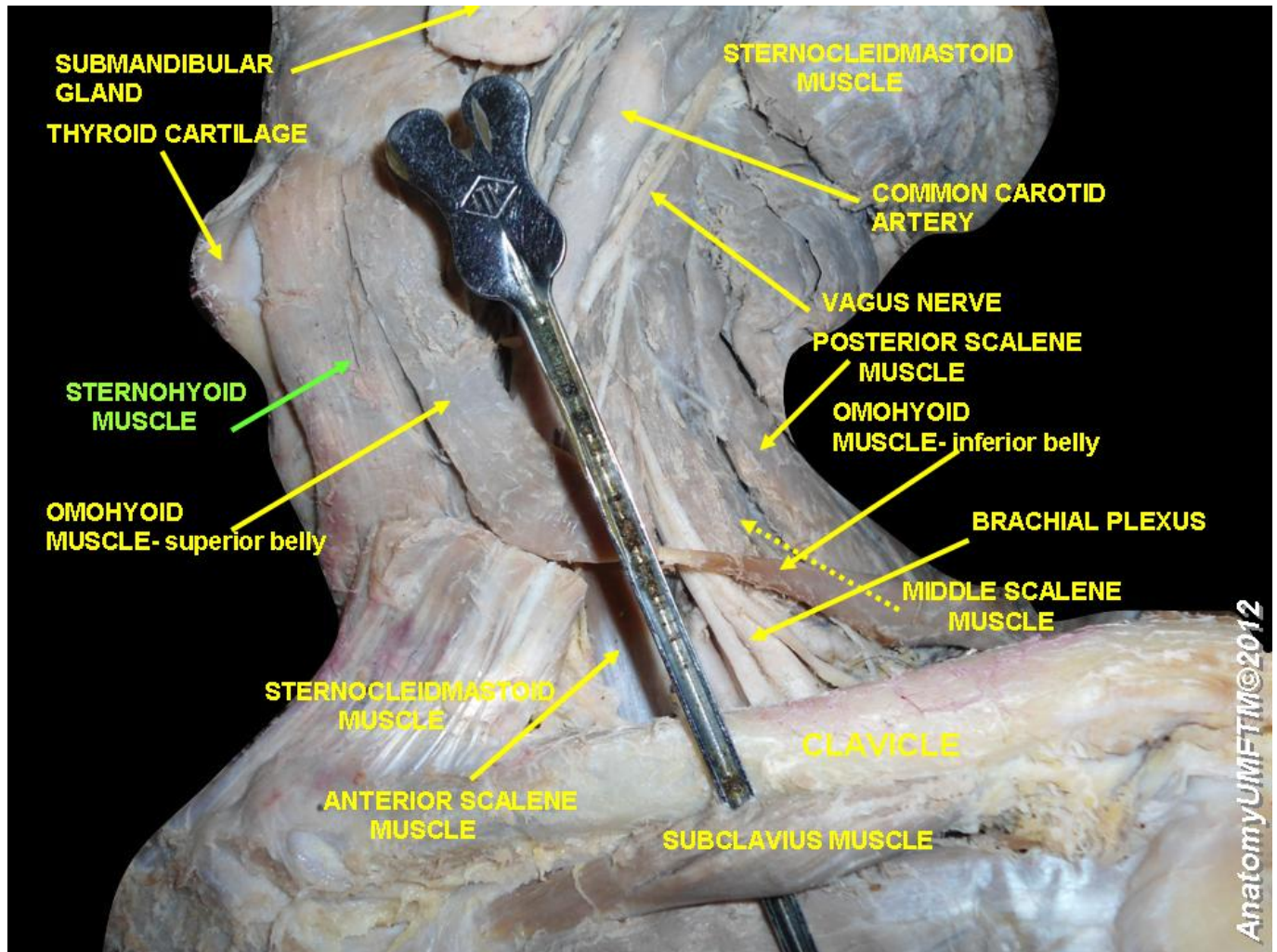

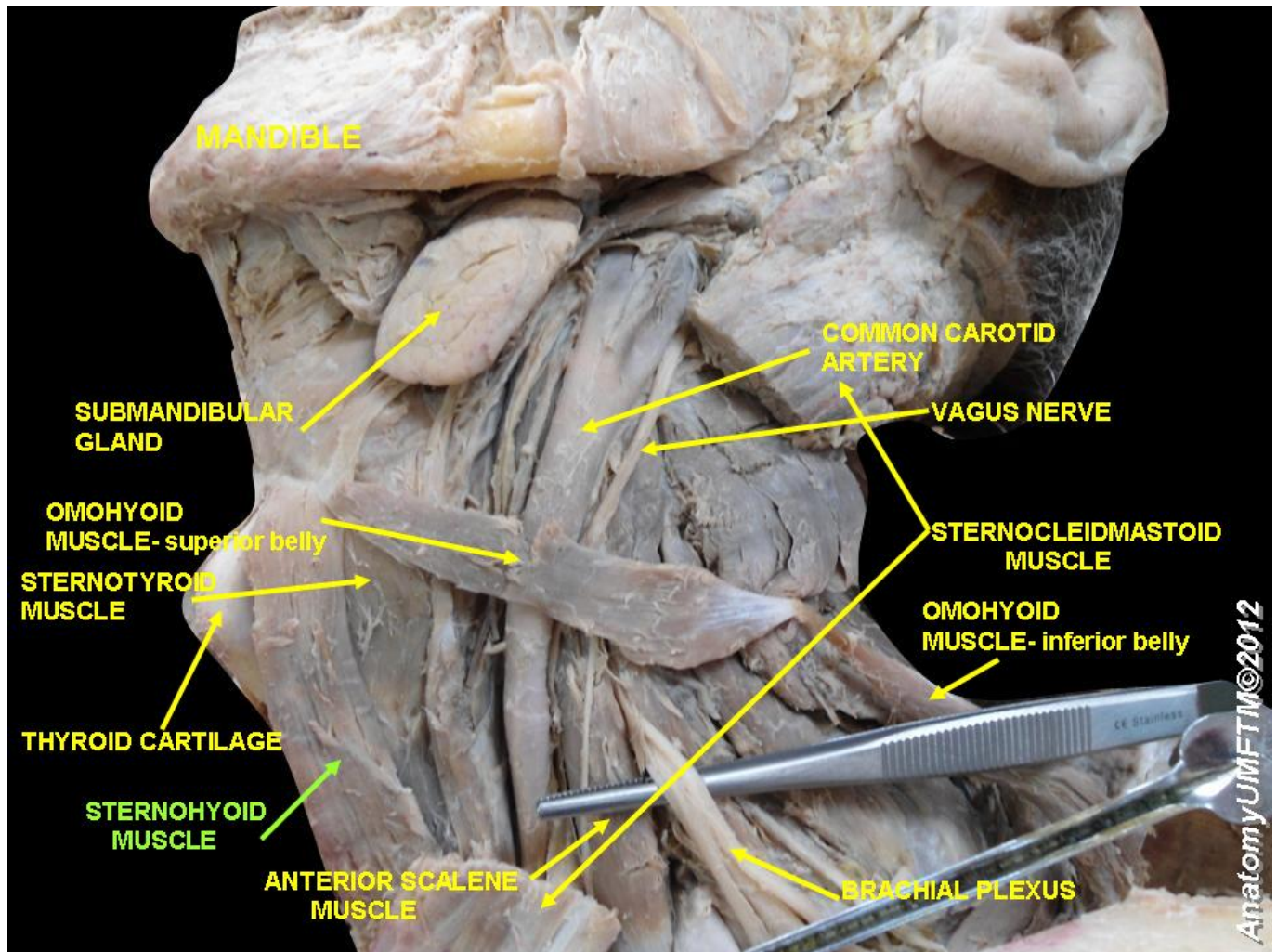

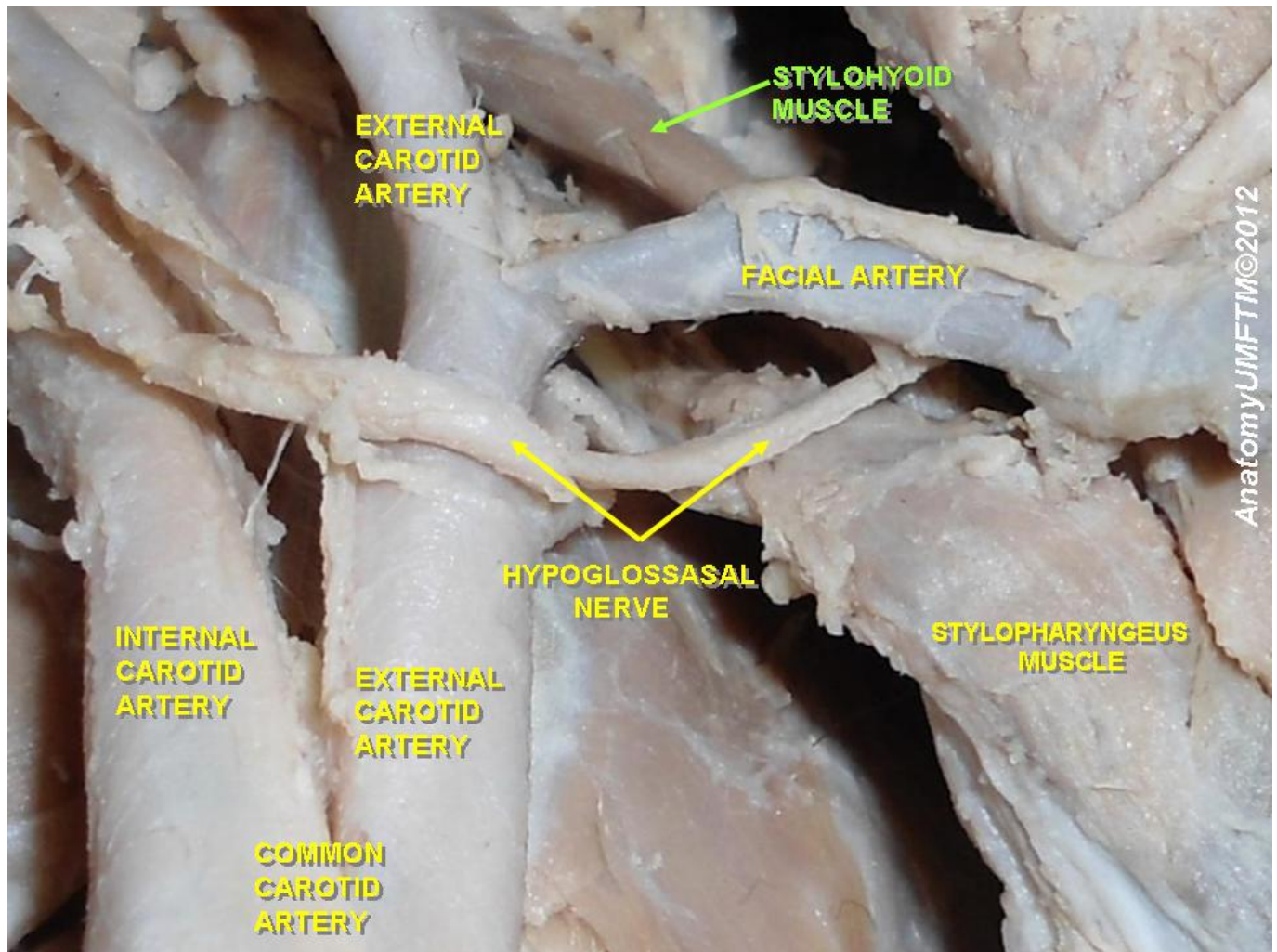

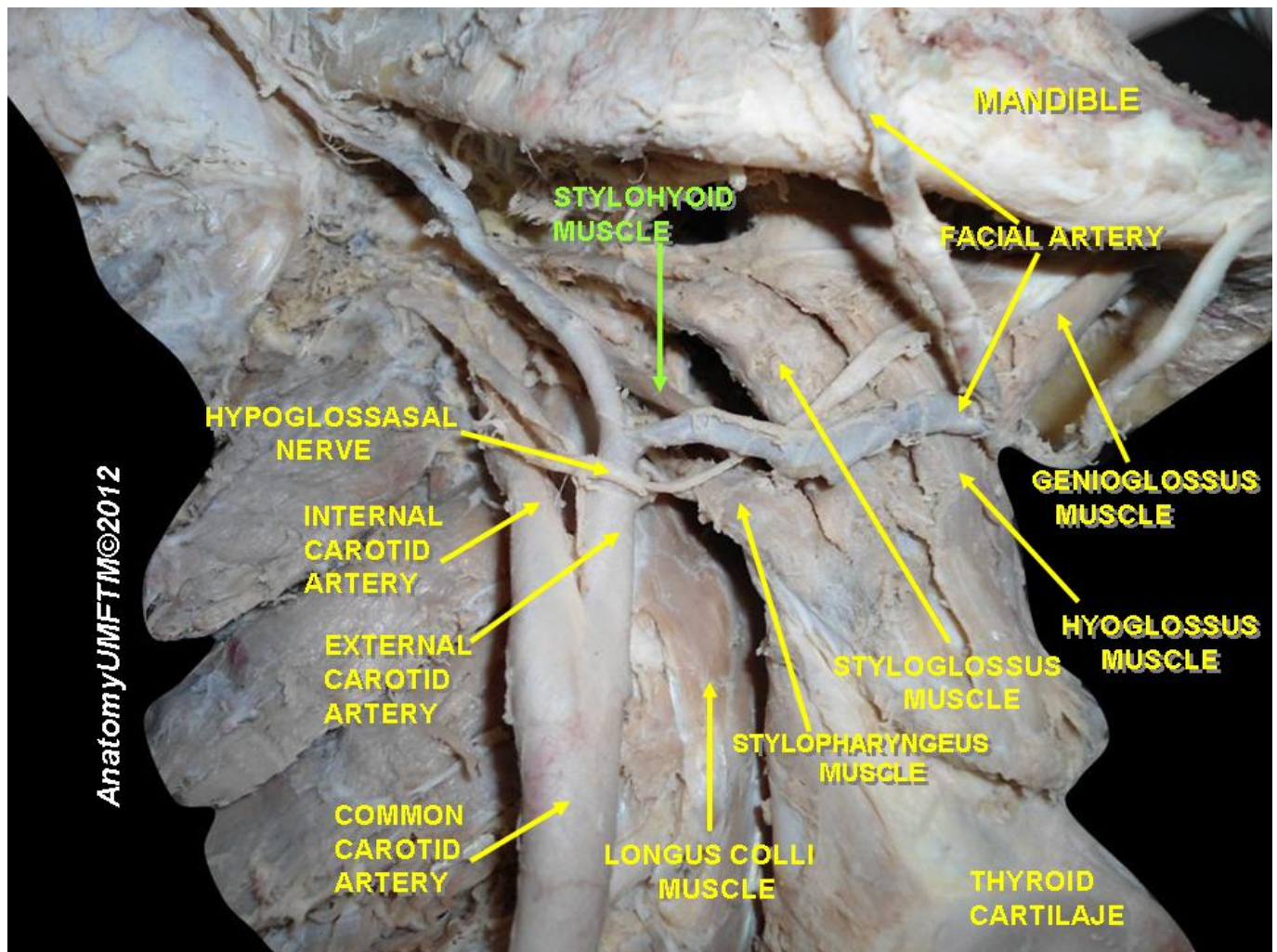

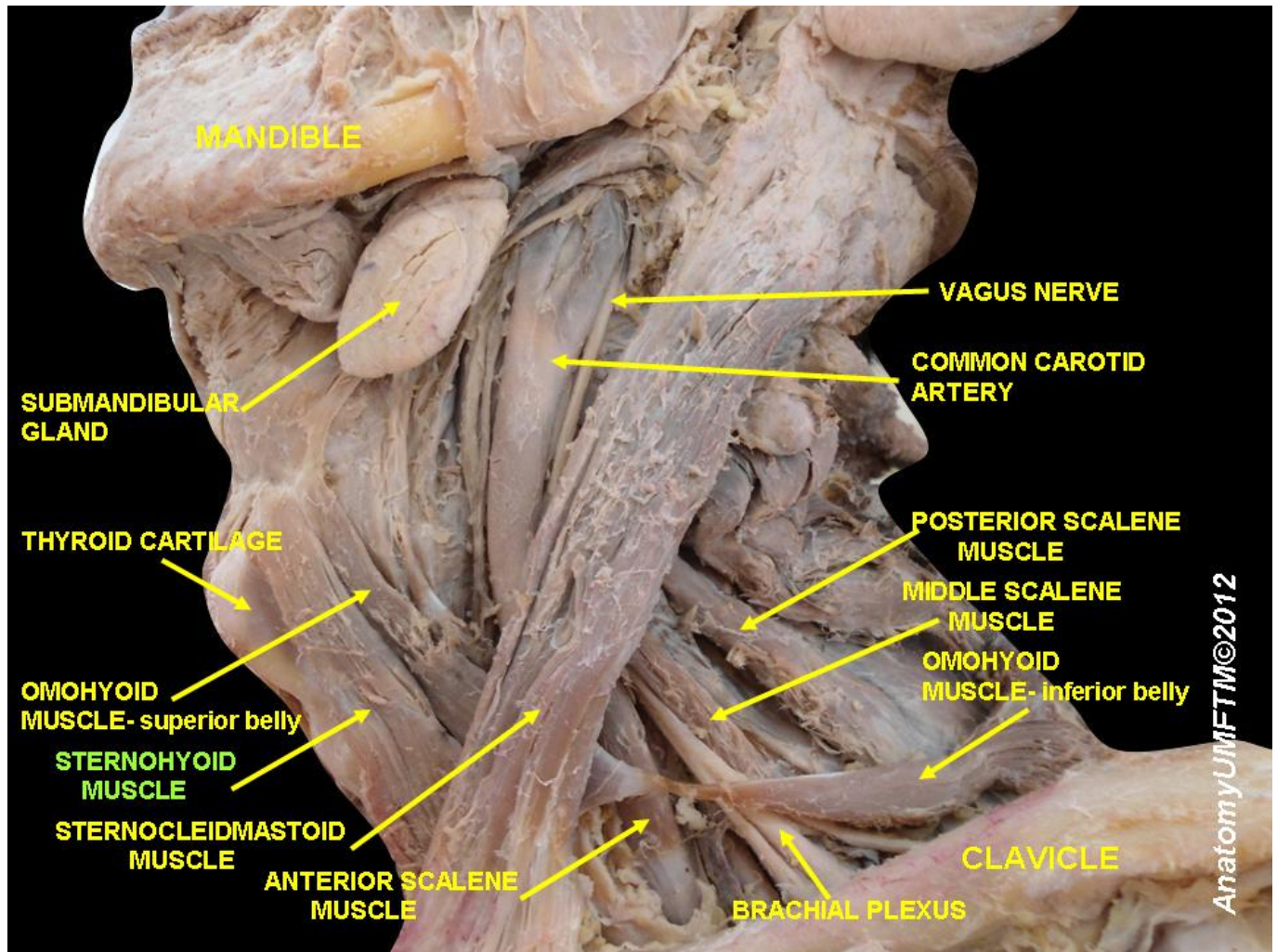

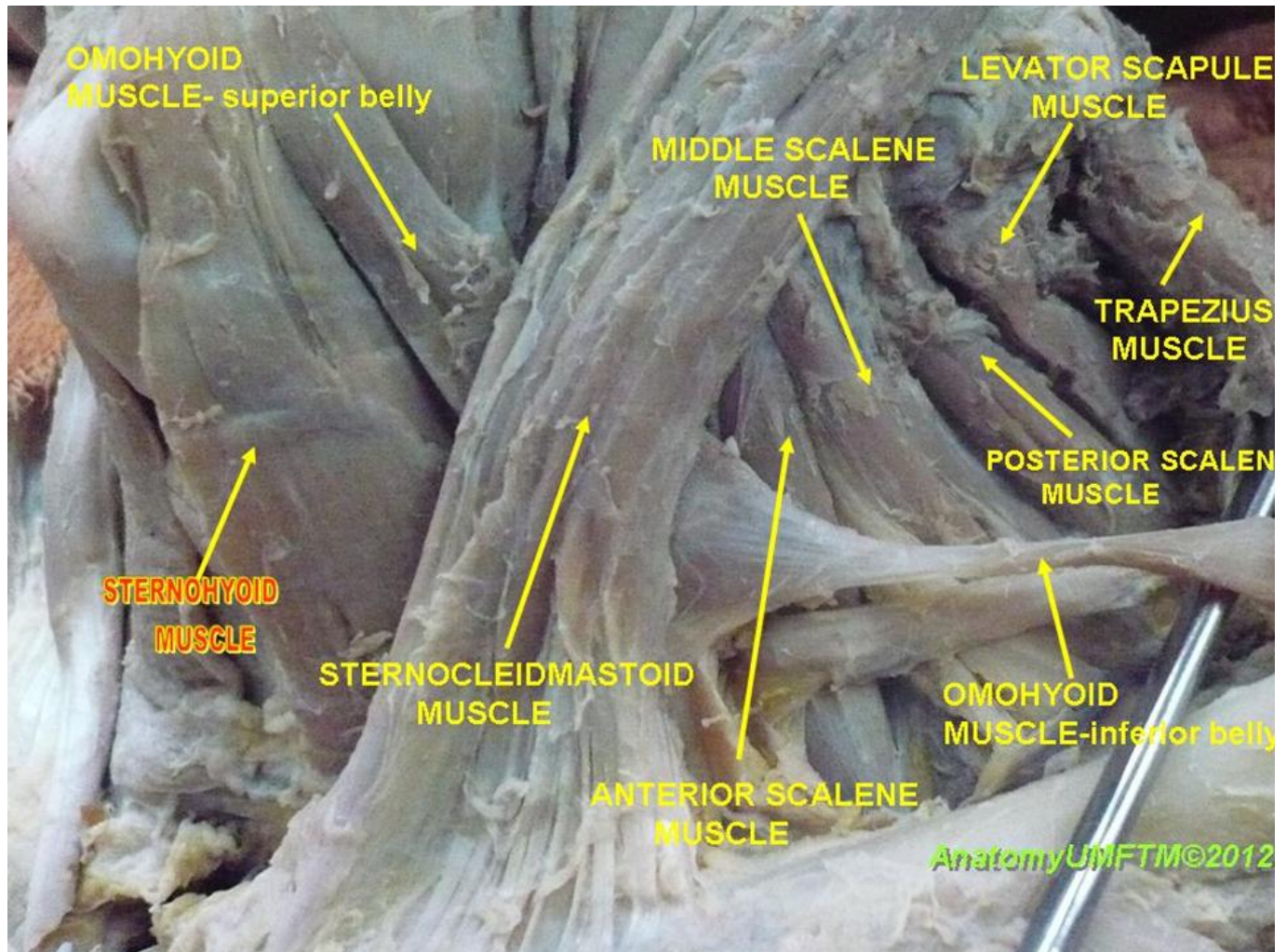

From:

<https://mail.mantrakshar.co.in/> - Kshtrgyn

Permanent link:

<https://mail.mantrakshar.co.in/doku.php/en/neck?rev=1679642325>

Last update: **2023/03/24 07:18**

