Table of Contents

POSTERIOR ARM MUSCLES AND SPACES

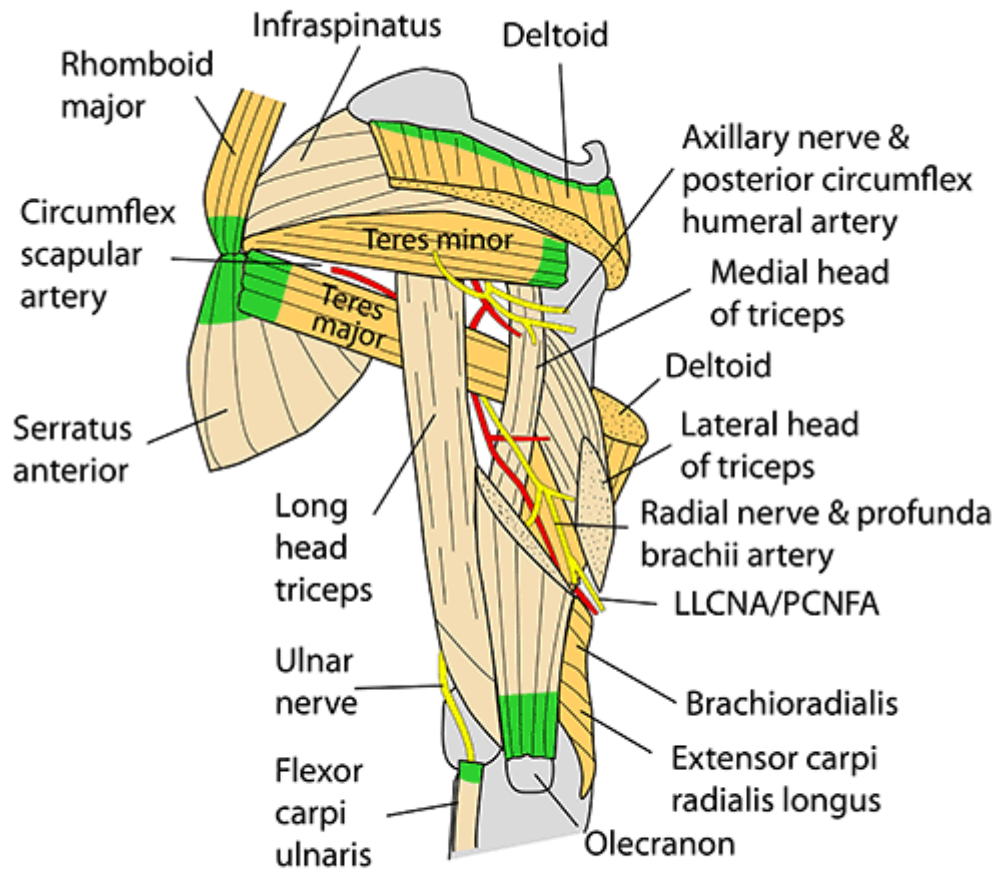

LLCNA - Lower lateral cutaneous nerve of arm

PCNFA - Posterior cutaneous nerve of forearm

QUADRANGULAR AND TRIANGULAR SPACES

Viewed from
in front



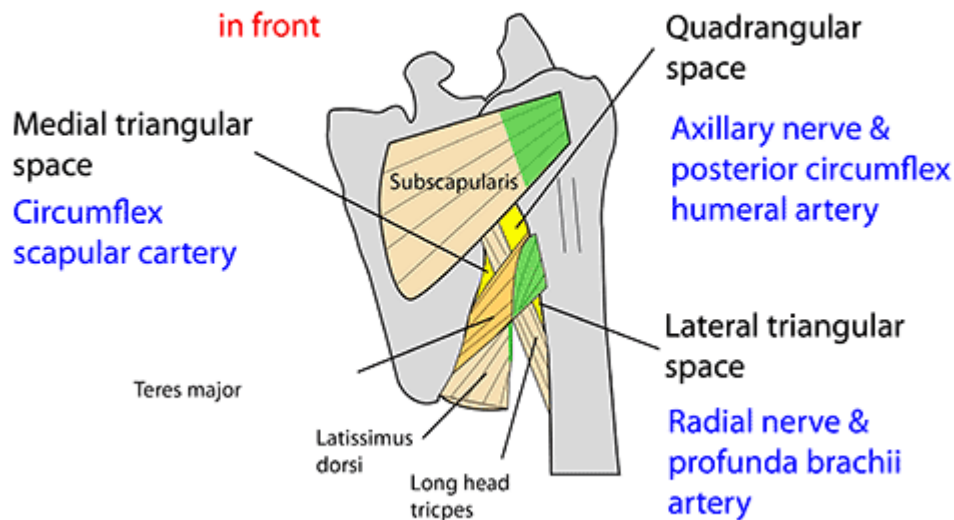

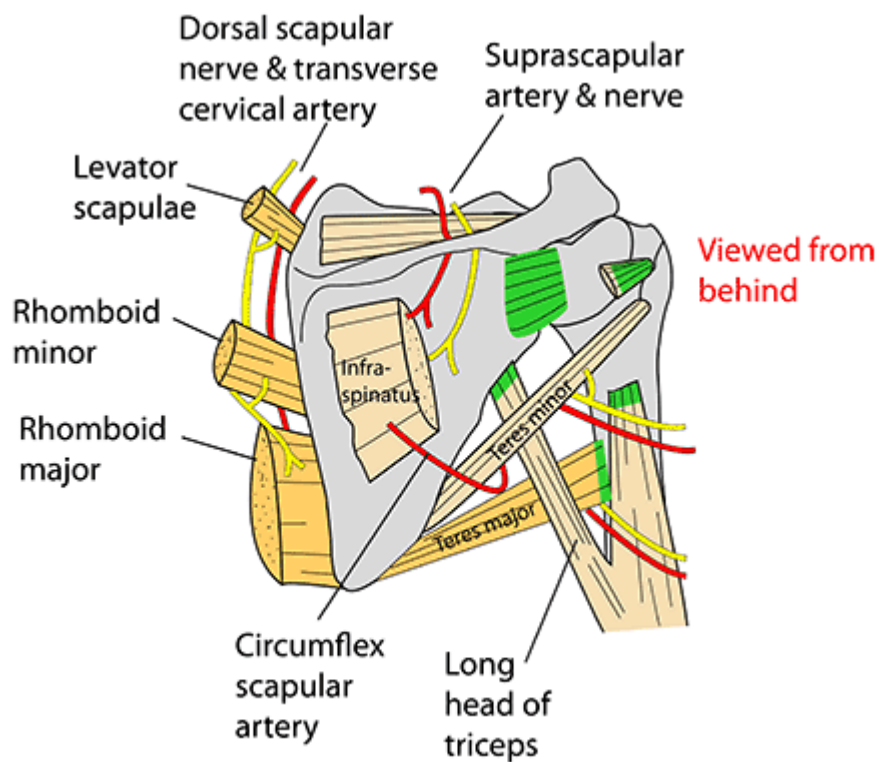

AXIAL (CROSS) SECTION OF MID RIGHT ARM VIEWED FROM BELOW



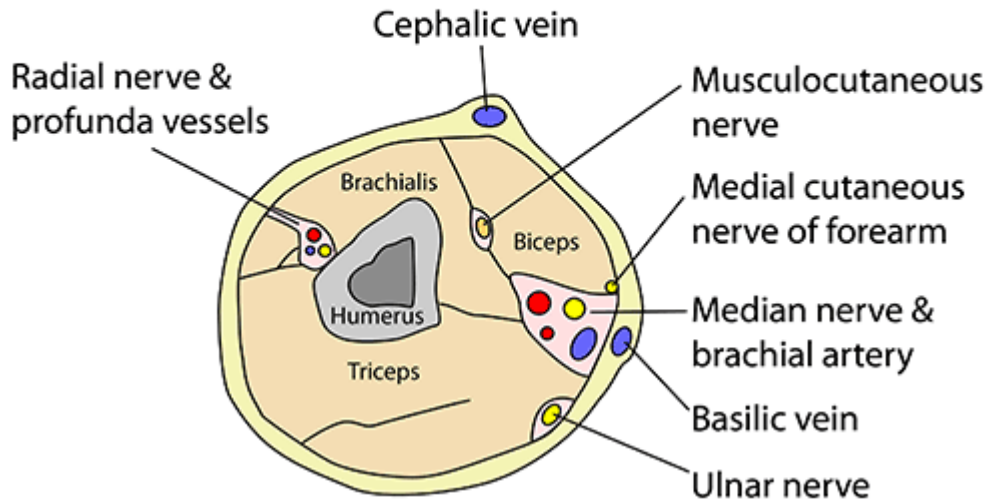

RELATIONS OF BRACHIAL ARTERY

Medial: Upper half - ulnar nerve, basilic vein
Lower half - median nerve

Lateral: Upper half - median nerve, biceps
Lower half - biceps

Posterior: Upper third - triceps
Middle third - coracobrachialis
Lower third - brachialis

QUADRANGULAR AND TRIANGULAR SPACES



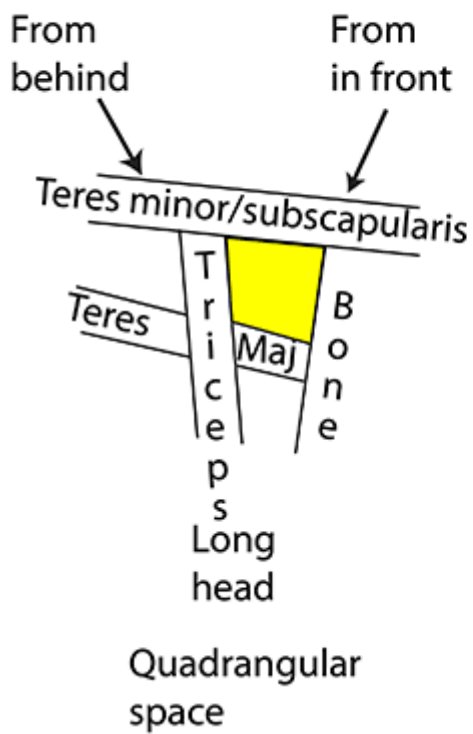

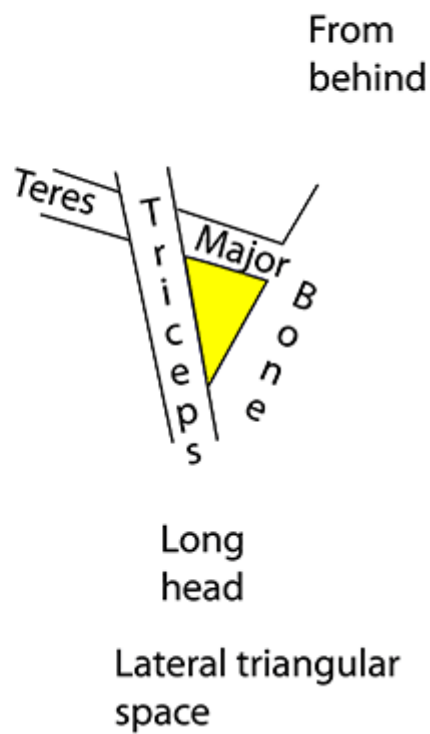

AXIAL (CROSS) SECTION OF MID RIGHT ARM VIEWED FROM BELOW



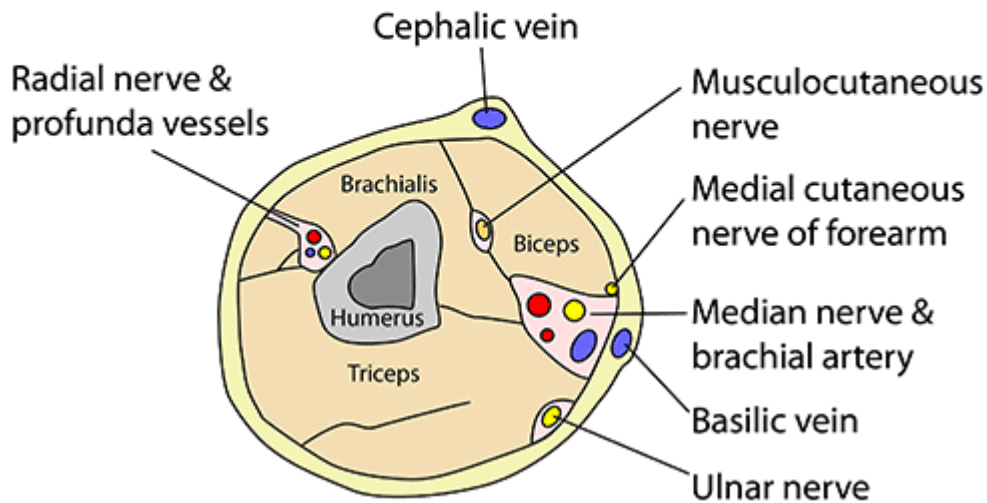

RELATIONS OF BRACHIAL ARTERY

Medial: Upper half - ulnar nerve, basilic vein
Lower half - median nerve

Lateral: Upper half - median nerve, biceps
Lower half - biceps

Posterior: Upper third - triceps
Middle third - coracobrachialis
Lower third - brachialis

From:

<https://mail.mantrakshar.co.in/> - Kshtrgyn

Permanent link:

<https://mail.mantrakshar.co.in/doku.php/en/posterior-arm?rev=1657015656>

Last update: **2022/07/05 10:07**

