

Table of Contents

TEMPLE 3

Superficial Temporal Region 3

TEMPLE

- Fossa Temporalis (temporal fossa)

Superficial Temporal Region

- skin
- superficial fascia
- thin extension of epicranial aponeurosis
- temporal fascia
- temporalis muscle
- pericranium

TEMPORAL FOSSA

RIGHT



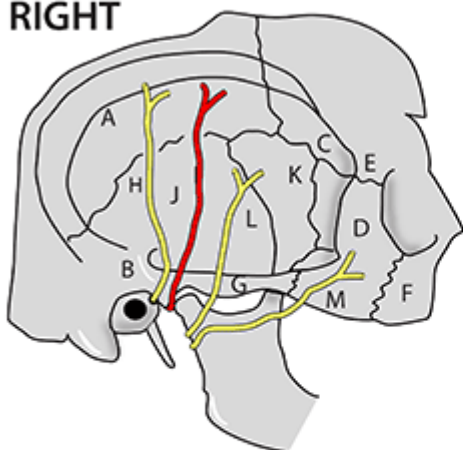

Medial to temporalis - attached inferior to inferior temporal line (A)
Roof: Temporalis fascia
Posterior: Supramastoid crest (B)
Floor: Skull - pterion (C)
Anterior: Zygoma (D), zygomatic process of frontal bone (E) & zygomatic process of maxilla (F)
Inferior: Zygomatic arch & zygomatic process of temporal bone (G)

Contains: Temporalis, deep temporal arteries (maxillary), deep temporal nerves (Vc), Superficial temporal artery (external carotid).
 Auriculotemporal nerve (H) from Vc

Other structures shown: temporal bone (J), greater wing of sphenoid (K), Temporal branch of VII (L) zygomatic branch of VII (M)

From:

<https://mail.mantrakshar.co.in/> - Kshtrgyn

Permanent link:

<https://mail.mantrakshar.co.in/doku.php/en/temple?rev=1680592505>

Last update: **2023/04/04 07:15**

