Table of Contents

URETER 3

URETER



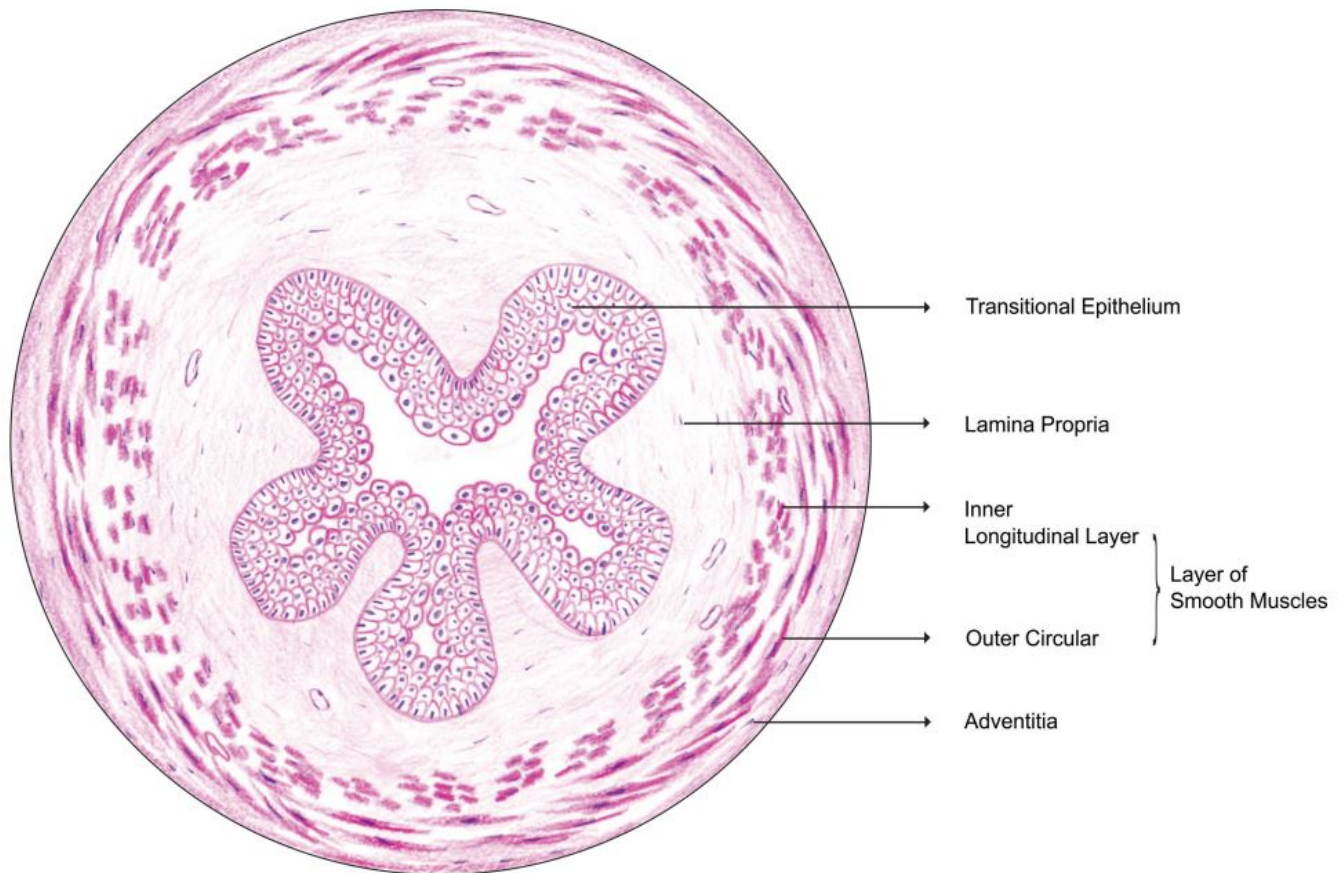

Ureter- Cross Section



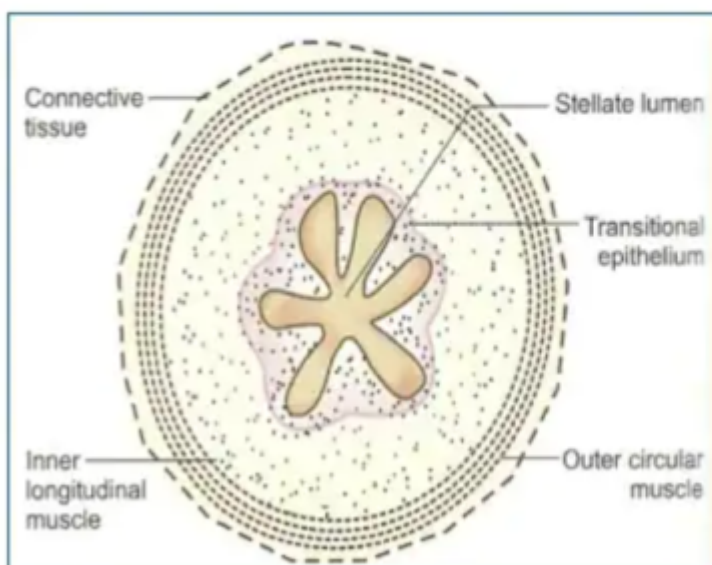

• 3 layers of tissue

- Outer layer
 - Fibrous tissue
- Middle layer
 - Muscle
- Inner layer
 - Epithelium

From:

<https://mail.mantrakshar.co.in/> - **Kshtrgyn**

Permanent link:

<https://mail.mantrakshar.co.in/doku.php/en/ureter?rev=1659869729>

Last update: **2022/08/07 10:55**

