Table of Contents

URETER

3

URETER



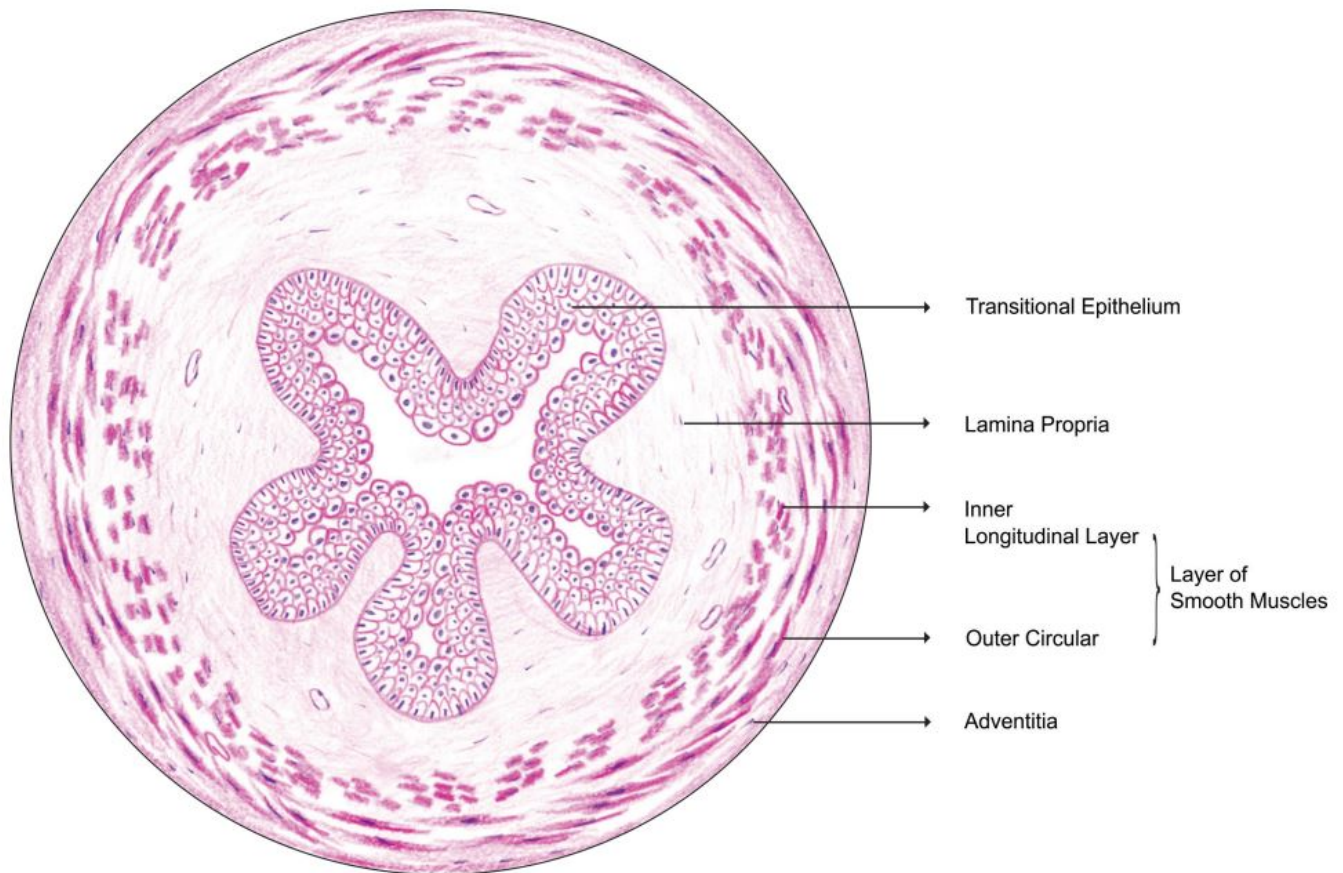

Ureter- Cross Section



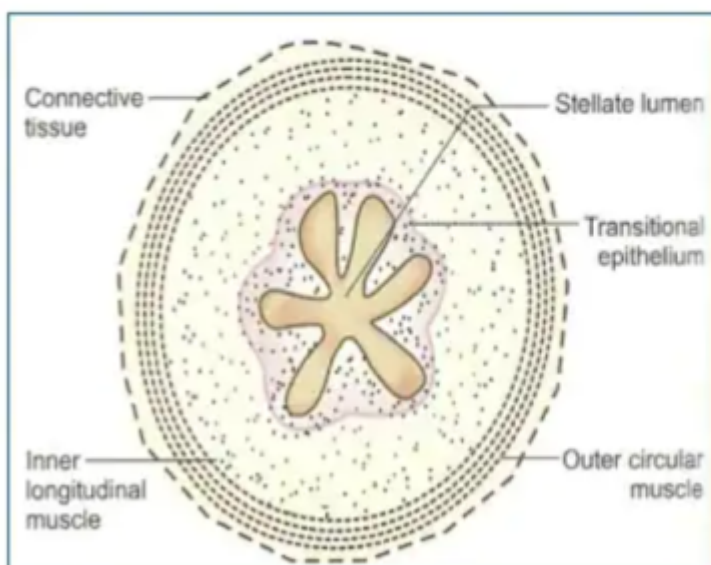

• 3 layers of tissue

- Outer layer
 - Fibrous tissue
- Middle layer
 - Muscle
- Inner layer
 - Epithelium

From:

<https://mail.mantrakshar.co.in/> - Kshtrgyn

Permanent link:

<https://mail.mantrakshar.co.in/doku.php/en/ureter?rev=1680445488>

Last update: **2023/04/02 14:24**

