Table of Contents

URETER 3

URETER



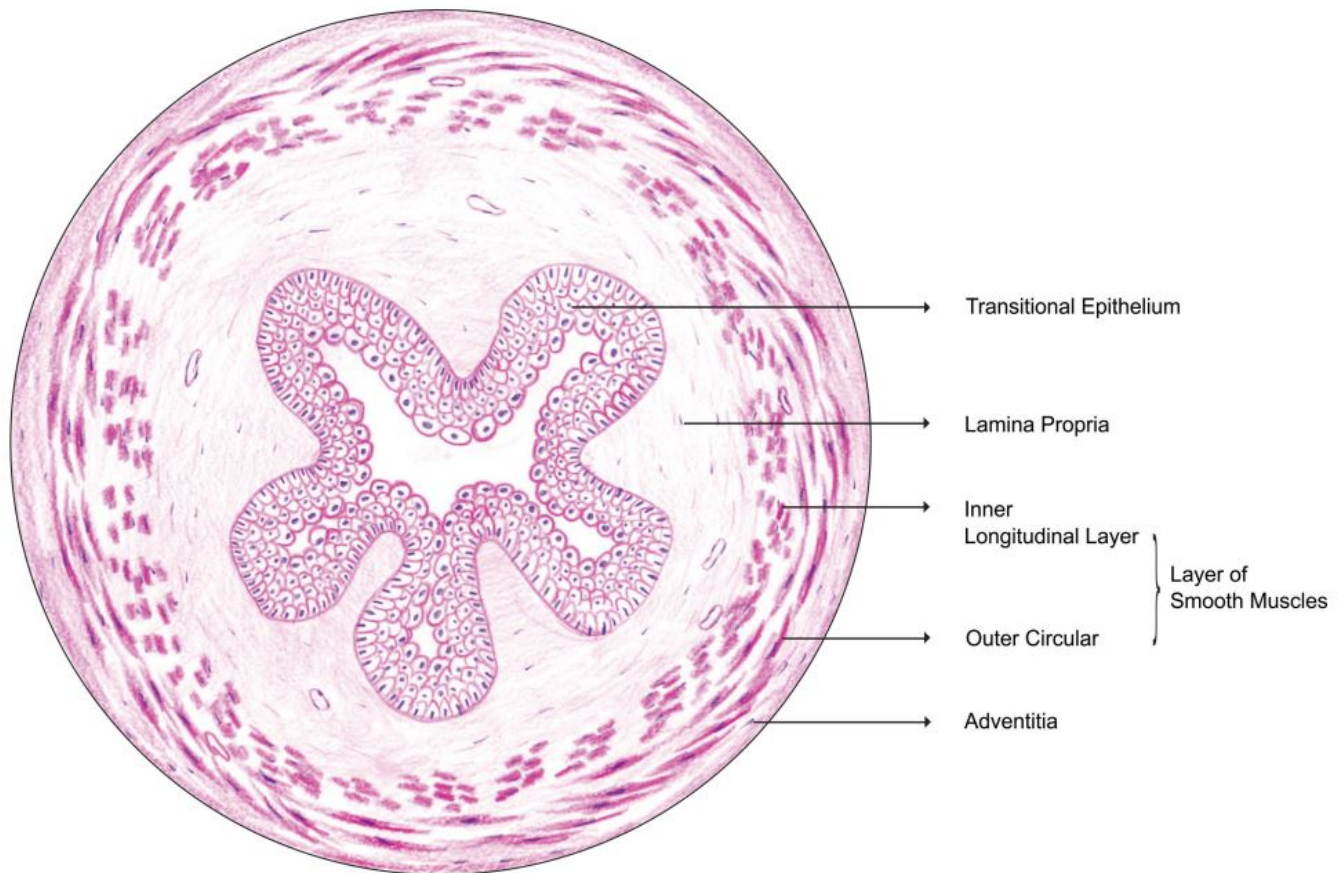

Ureter- Cross Section



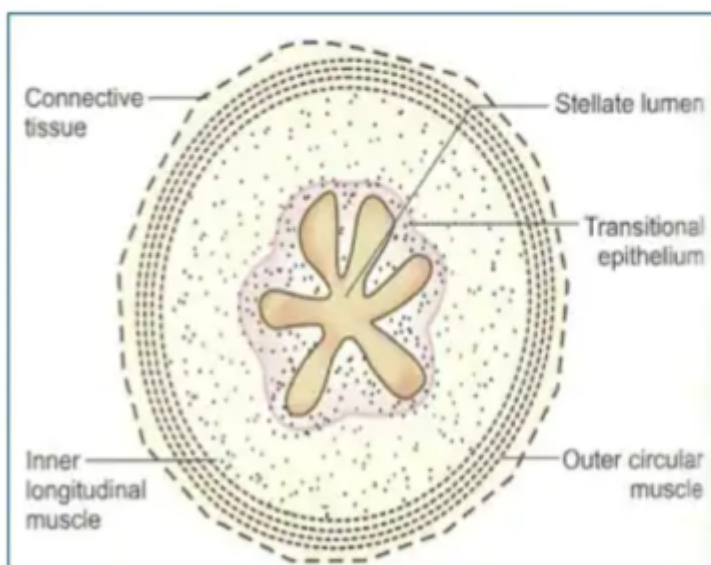

• 3 layers of tissue

- Outer layer
 - Fibrous tissue
- Middle layer
 - Muscle
- Inner layer
 - Epithelium

URETER	URETER
Pars abdominalis	Abdominal part
Pars pelvica	Pelvic part

Pars intramuralis	Intramular part
Tunica adventitia	Adventitia
Tunica muscularis	Muscular layer; muscular coat
Tunica mucosa	Mucosa; mucous membrane

From:

<https://mail.mantrakshar.co.in/> - Kshtrgyn

Permanent link:

<https://mail.mantrakshar.co.in/doku.php/en/ureter?rev=1680445511>

Last update: **2023/04/02 14:25**

