Table of Contents

URETER 3

URETER

- URETER
 - Abdominal part
 - Pelvic part
 - Intramural part
 - Adventitia
 - Muscular layer; muscular coat
 - Mucosa; mucous membrane



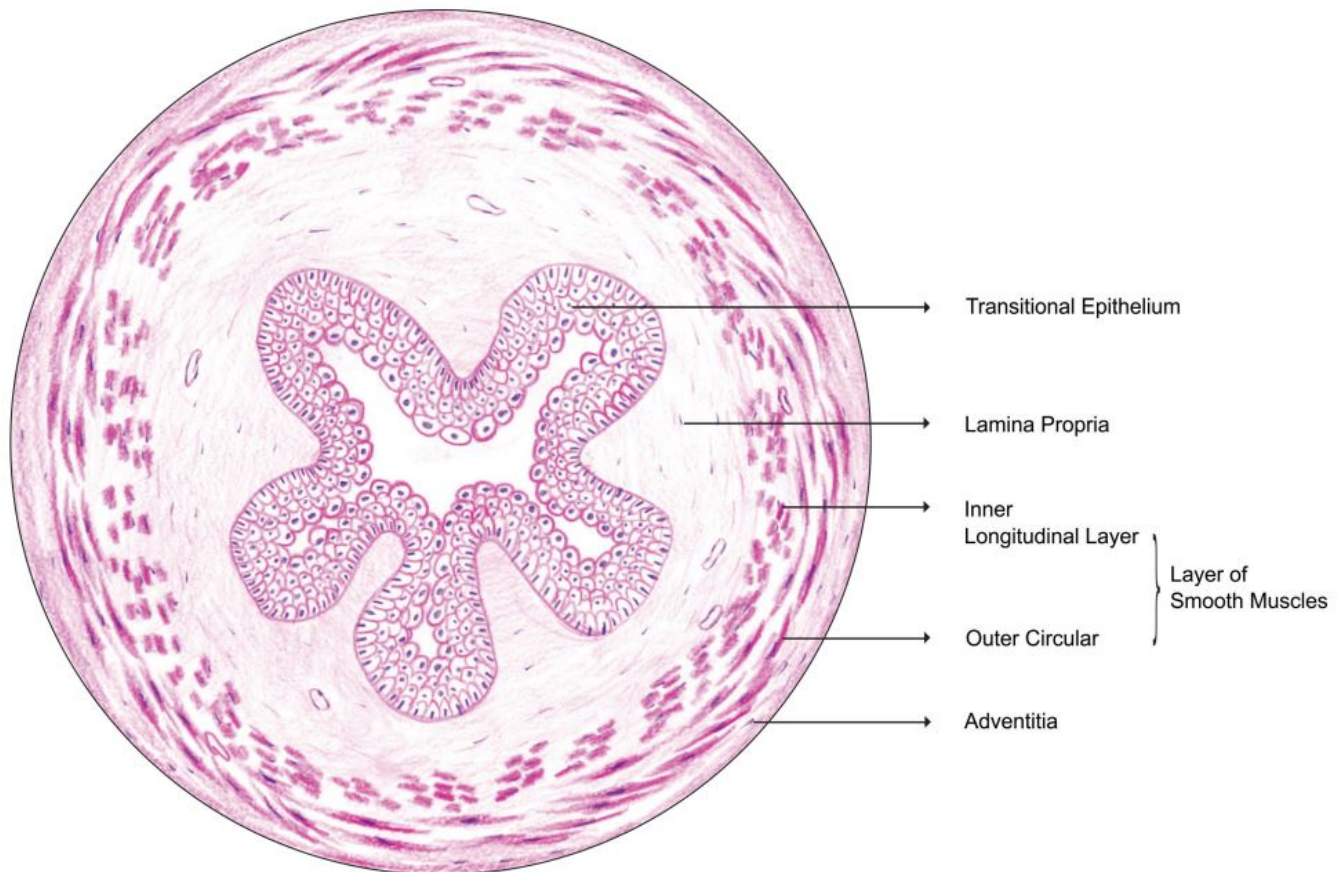

Ureter- Cross Section



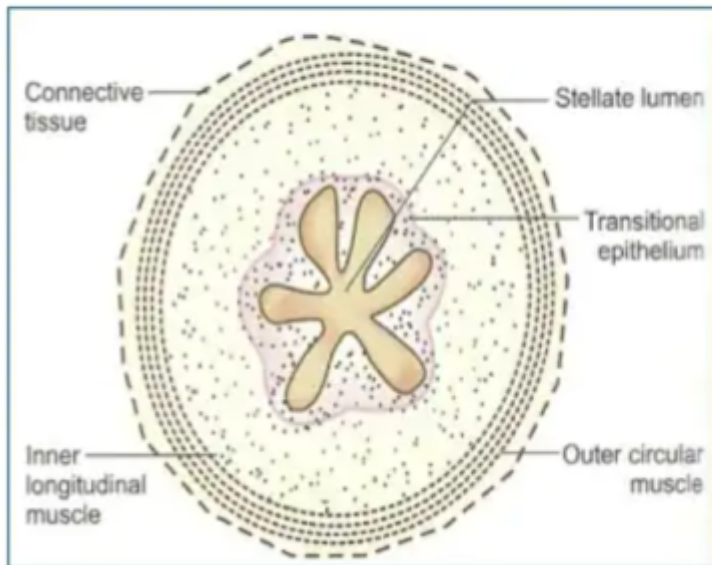

- 3 layers of tissue

- Outer layer
 - Fibrous tissue
- Middle layer
 - Muscle
- Inner layer
 - Epithelium

URETER	URETER
Pars abdominalis	Abdominal part
Pars pelvica	Pelvic part
Pars intramuralis	Intramural part
Tunica adventitia	Adventitia
Tunica muscularis	Muscular layer; muscular coat
Tunica mucosa	Mucosa; mucous membrane

From:
<https://mail.mantrakshar.co.in/> - Kshtrgyn

Permanent link:
<https://mail.mantrakshar.co.in/doku.php/en/ureter?rev=1686825267>

Last update: **2023/06/15 10:34**

