Table of Contents

VAS DEFERENS 3

VAS DEFERENS

- Scrotal part
- Funicular part
- Inguinal part
- Pelvic part
- Ampulla of ductus deferens
 - Diverticula of ampulla
- Adventitia
- Muscular layer; muscular coat
- Mucosa; mucous membrane



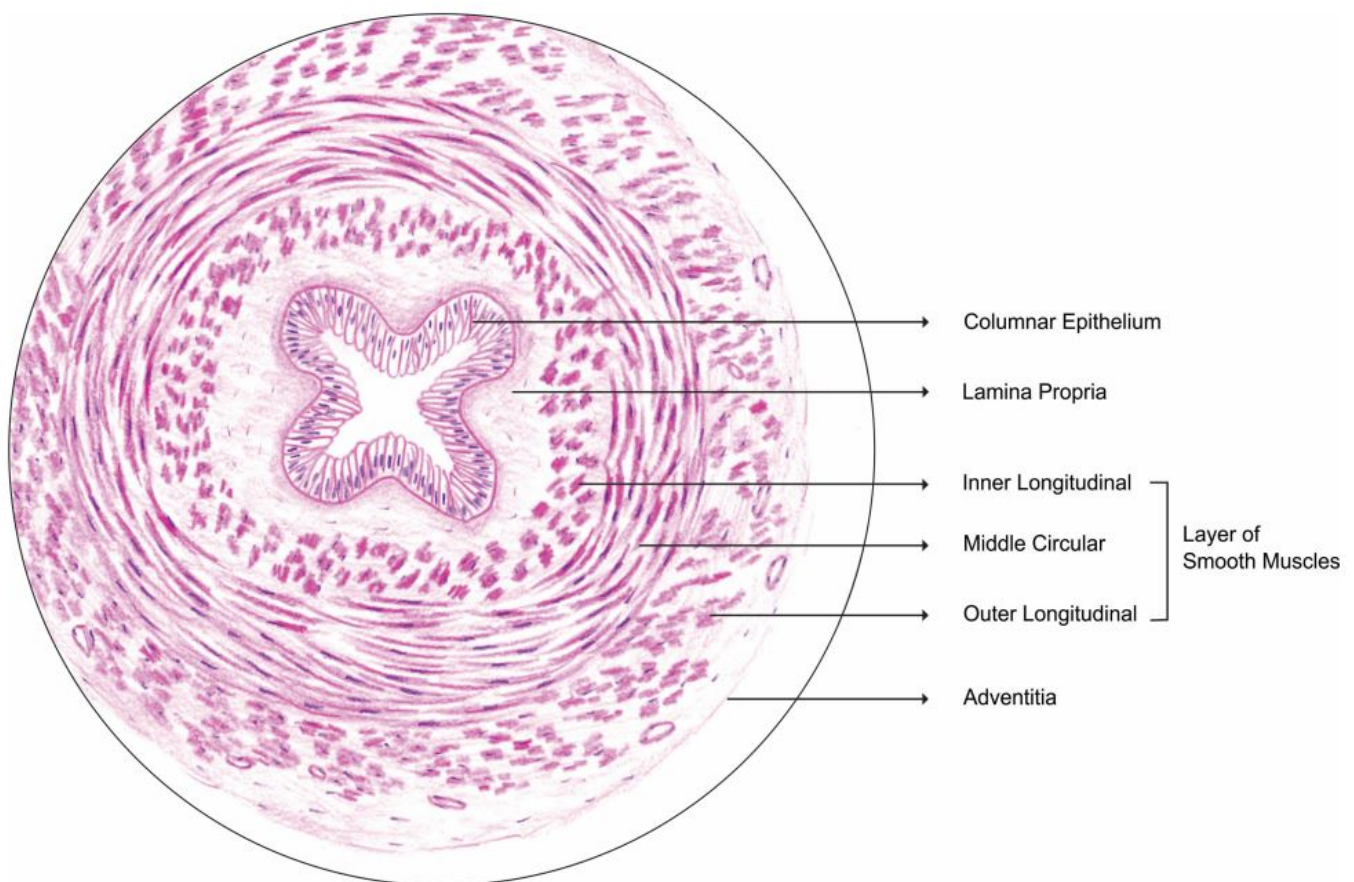

From:
<https://mail.mantrakshar.co.in/> - Kshtrgyn

Permanent link:
https://mail.mantrakshar.co.in/doku.php/en/vas_deferens?rev=1686826459

Last update: **2023/06/15 10:54**

