Table of Contents

VAS DEFERENS 3

VAS DEFERENS

- Scrotal part
- Funicular part
- Inguinal part
- Pelvic part
- Ampulla of ductus deferens
 - Diverticula of ampulla
- Adventitia
- Muscular layer; muscular coat
- Mucosa; mucous membrane
- synonyms
 - ductus deferens , vas deferens , deferent duct
- definition
 - thickwalled muscular tube transmits spermatozoa from epididymis to ejaculatory duct
- length
 - 45cm
- arterial supply
- **nerve** supply
- histology
- location
 - inside scrotum
 - begins as
 - continuation of **tail** of epididymis
 - posterior border of testis
 - tortuous
 - gradually straighten
 - ascends medial to epididymis
- inside inguinal canal
 - spermatic cord
 - lies vertically in posterior part
 - runs upwards to superficial inguinal ring
- in greater **pelvis**
 - at **deep** inguinal ring
 - leaves spermatic cord
 - hooks round lateral side of inferior epigastric artery
 - passes backwards and medially
 - across external iliac vessels
 - enters in
- in lesser **pelvis**



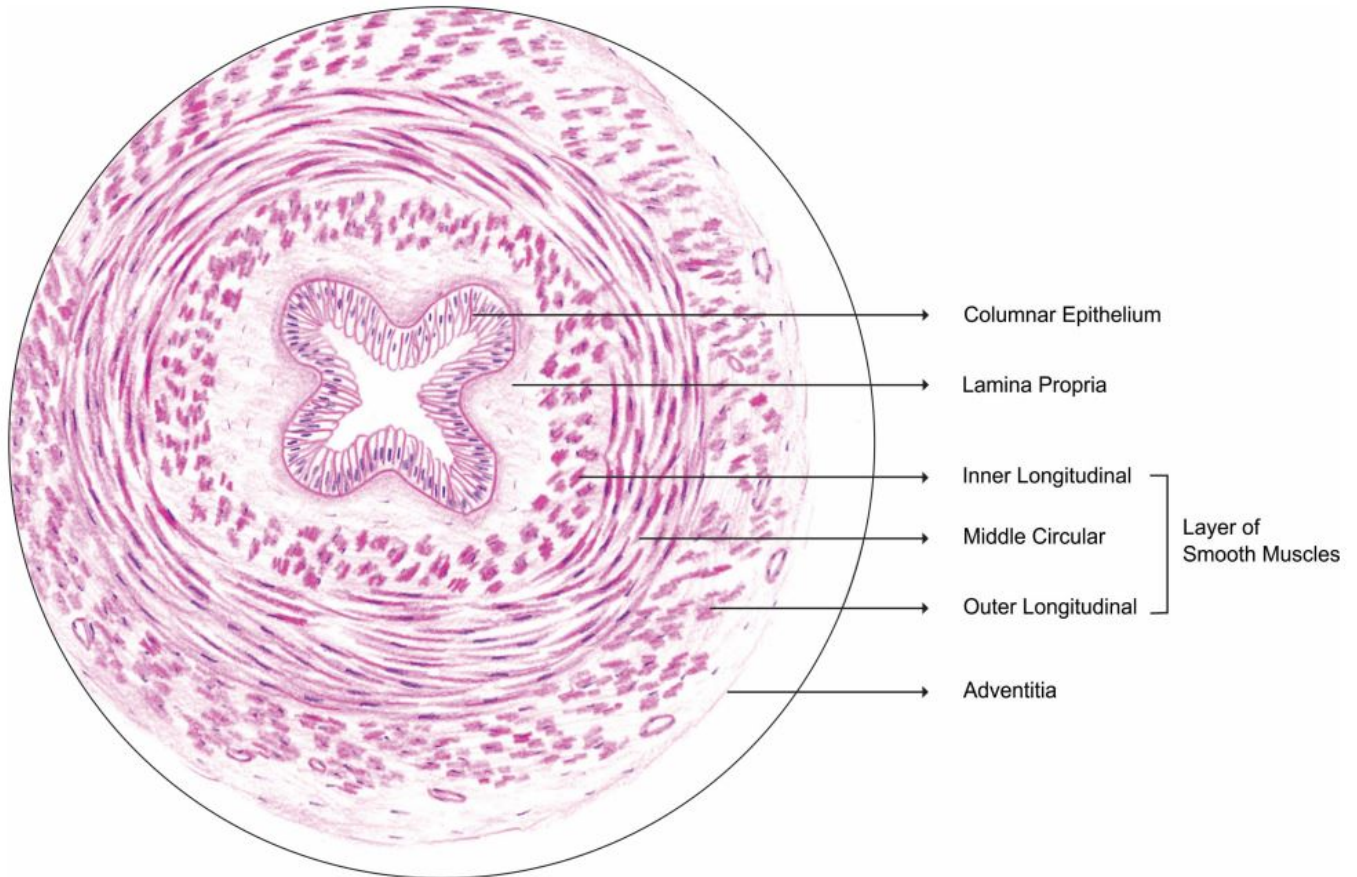

From:

<https://mail.mantrakshar.co.in/> - Kshtrgyn

Permanent link:

https://mail.mantrakshar.co.in/doku.php/en/vas_deferens?rev=1686827420

Last update: **2023/06/15 11:10**

