

Table of Contents

PASSAGE

.....

3

Wide

.....

5

Narrow

.....

6

PASSAGE

- **passage** , route
 - **an action** of going by **passage**
 - through , via , means , medium , voyage
 - general names for which are
 - canal , meatus , fistula , shunt , sinus , tube , gullet , tract , pipe
 - canaliculi , tubules , ductules ,
 - road , street
- Passages present inside **human body**
 - macroscopic passages
 - **TUBULAR SYSTEMS**
 - esophagus , intestines
 - **ureter**
 - trachea , bronchus
 - fallopian tubes
 - capillaries , anastomosis
 - vessel , artery , vein , lymph vessel
 - aqueduct
 - Microscopic passages
- Abnormal passages found inside **human body** as a pathological passages
 - Types of fistula
 - 1.tracheoesophageal fistula
 - 2.branchial fistula
 - 3.rectovaginal fistula
 - 4.rectovesical fistula
 - 5.uterovesical fistula
 - Shunt
 - Sinus
- passages used for transportation in real world
 - road , street , highway

विवर
सिंह द्वार
कुहर

- **passage** on roads - मार्ग,पथ ,सड़क
- **passage** on lands - रास्ता , गली , नाली
- **passage** inside **human body** - धमनी , शिरा , वाहिका , वाहिनी
- **passage** inside land - गुप्तमार्ग ,
- **passage** in **air** - हवाईमार्ग
- **passage** in sea -

नाल		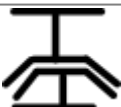 route	नालब्रण , नाली , नालिका
-----	---	-------	-------------------------

पथ		 passage	विपथन , राजपथ		
कुहर		 meatus	कुहर		
		vessel	blood vessel , lymph vessel ,		
		pipe	food pipe (oesophagus - ग्रसनली) , ग्रसनी (pharynx) , trachea (श्वास-प्रणाल) , bronchi (wind pipe - श्वसनी) , bronchiole (श्वसनिका)		
वाहिनी		duct	ductus deferens, ductus arteriosus , aqueduct , excretory duct , bile duct ,		
पार्श्वपथ		shunt			
विवर		sinus			
नालव्रण		fistula			
शाखामिलन		anastomosis			
					SUFFIX
पद्य , प्रपाथ		रास्ता		  Passage	
		शरा		  Highway	
वीथी		गली		 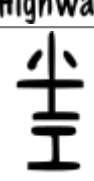 Street	
सरणी		सड़क		 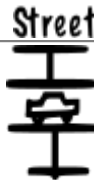 Road	
मार्ग		route	Vṛddhi derivative of मृग (mr̥ga, "game animal; deer")	  Route	
		पटरी		  Track	tract

				SUFFIX
	राह			
			 Way	
			tunnel	
			drainage	
वाहिका	नली			
			 Vessel	
धमनी	artery			
			 Artery	
शीरि	नस			
			 Vein	
दण्डगोल	सिलेंडर			
			 Cylinder	
नाडी	नालिका			

गमथ				
	मोहल्ला			
			maze	
			duct	
			canal	
			gullet	
			meatus	
1- विवर 2- खातिका 3- साइनस, शिरानाल 4- नाड़ीव्रण			sinus	
पार्श्वपथ			shunt	
सम्मिलन, शाखामिलन			anastomosis	
नालव्रण			fistula	

Wide



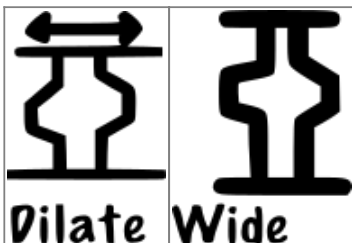

Narrow



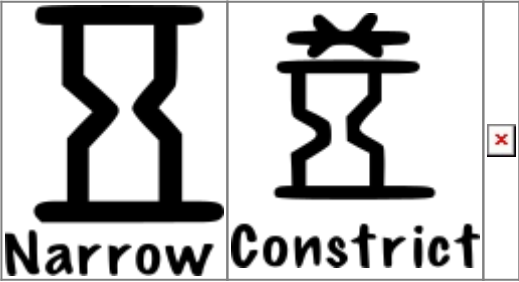

From:
<https://mail.mantrakshar.co.in/> - Kshtrgyn

Permanent link:
https://mail.mantrakshar.co.in/doku.php/hi/dictionary/passage_semantograms?rev=1710594691

Last update: 2024/03/16 13:11

